

Patient Name	Mrs. DHANPATI	Client Name	Civil Hospital-P	Specimen Received	15/11/2018
Age/Sex	59/F	Client Code	MolQ1681P	Specimen Type	Tissue
Patient ID	011811150164	Ref. Doctor	DR SWATI SINGH	Collection Date	15/11/2018
Specimen ID	MOLQ/B-1248/18			Report Date	17/11/2018

SURGICAL PATHOLOGY REPORT

UTERUS

DIAGNOSIS

CHRONIC CERVICITIS

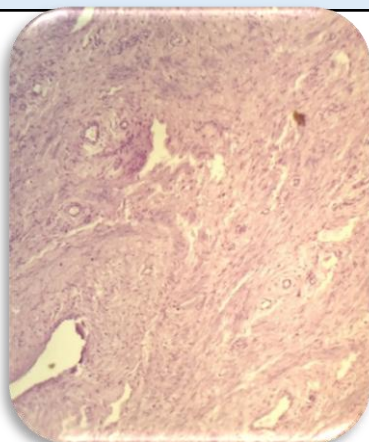

SPECIMEN

Uterus

GROSS

Received 8x4.2cm uterus with cervix.

Microscopy

Section examined shows

1. Endometrium with cystically dilated glands.
2. Myometrium with muscle bundle.
3. Cervix with mononuclear inflammatory cells.

Note : All biopsy specimen will be stored for 15 (fifteen)days, block and slides for 5(five) years only from the time of receipt at the laboratory. No request ,for any of the above ,will be entertained after the due date.

Reference

- i) Rosai and Ackerman's Surgical Pathology.
- ii) Modern Surgical Pathology.

Gulshan Yadav, MD
Consultant Pathologist