

Patient Name	Mrs. KAMAL	Client Name	Civil Hospital-P	Specimen Received	15/11/2018
Age/Sex	50/F	Client Code	MolQ1681P	Specimen Type	Tissue
Patient ID	011811150032			Collection Date	15/11/2018
Specimen ID	MOLQ/B-1247/18			Report Date	17/11/2018

SURGICAL PATHOLOGY REPORT

UTERUS

DIAGNOSIS

LEIOMYOMA

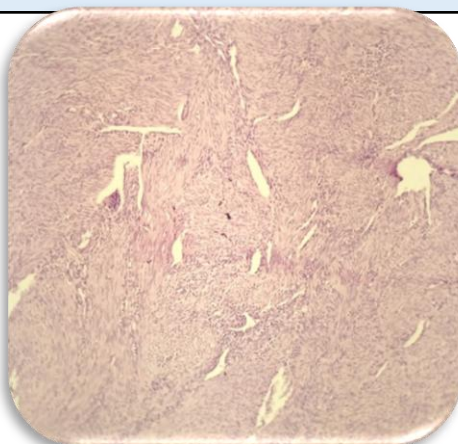

SPECIMEN

Uterus

GROSS

Received 11x4cm long uterus with cervix cut section shows 1x1 cm fibroid.

Microscopy

1. Section examined shows
 - Endometrium with proliferative phase.
 - Myometrium with superficial adenomyosis.
 - Cervix with mononuclear inflammatory cells.
 - Fibroid with interlacing muscle.

Note : All biopsy specimen will be stored for 15 (fifteen)days, block and slides for 5(five) years only from the time of receipt at the laboratory. No request ,for any of the above ,will be entertained after the due date.

Reference

- i) Rosai and Ackerman's Surgical Pathology.
- ii) Modern Surgical Pathology.

Gulshan Yadav, MD
Consultant Pathologist