

<b>Patient Name</b>	<b>Mrs. PREMWATI-19281</b>	<b>Client Name</b>	Pushpanjali Hospital	<b>Specimen Received</b>	14/11/2018
<b>Age/Sex</b>	65/F		Rewari	<b>Specimen Type</b>	Tissue
<b>Patient ID</b>	011811140262	<b>Client Code</b>	MolQ1789CM	<b>Collection Date</b>	14/11/2018
<b>Specimen ID</b>	MOLQ/B-1242/18	<b>Ref Doctor</b>	Dr. Kuldeep	<b>Report Date</b>	16/11/2018

## SURGICAL PATHOLOGY REPORT

### GALL BLADDER.

#### DIAGNOSIS

**CHOLECYSTITIS AND CHOLELITHIASIS.**

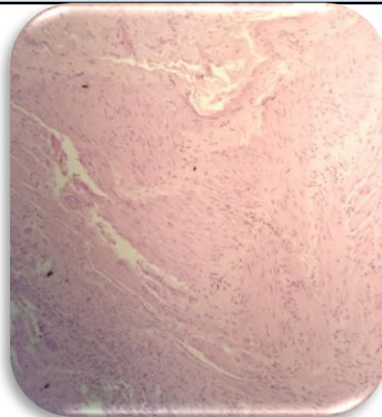

#### **SPECIMEN**

Gall Bladder.

#### **GROSS**

Received 6.6x3.2cm long gallbladder cut section shows stone .

#### **Microscopy**

1. Section examined shows ulcerative mucosa and rokitansky aschoff sinus with fibrocollagenous tissue and inflammatory cells.

**Note :** All biopsy specimen will be stored for 15 (fifteen)days, block and slides for 5(five) years only from the time of receipt at the laboratory. No request ,for any of the above ,will be entertained after the due date.

#### **Reference**

- i) Rosai and Ackerman's Surgical Pathology.
- ii) Modern Surgical Pathology.

A handwritten signature in black ink, appearing to read 'Gulshan'. The signature is written in a cursive style.

**Gulshan Yadav, MD  
Consultant Pathologist**