

Patient Name	Mrs. RAJBALA	Client Name	Patient Care Diagnostics,	Specimen Received	12/11/2018
Age/Sex	55/F		Faridabad	Specimen Type	Tissue
Patient ID	011811120151	Client Code	MolQ1774CM	Collection Date	12/11/2018
Specimen ID	MOLQ/B-1228/18	Ref. Doctor	Om Hospital	Report Date	14/11/2018

SURGICAL PATHOLOGY REPORT

UTERUS

DIAGNOSIS

LEIOMYOMA

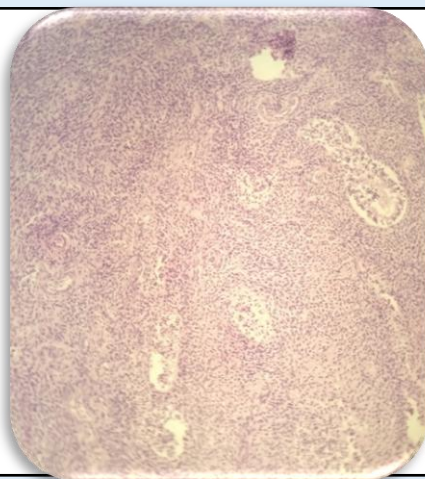

SPECIMEN

Uterus

GROSS

Received 9x7 cm uterus with cervix with bilateral adnexa. Ovary size: 3x2, 3.4x2.1 cm, fibroid 2x3 cm.

Microscopy


Section examined shows

1. Endometrium with proliferative phase
2. Myometrium with muscle bundles
3. Cervix with mononuclear inflammatory cells
4. Fibroid with interlacing muscle bundles
5. Ovary with hemorrhagic cyst and tube unremarkable
6. Other ovary with hemorrhagic cyst and tube unremarkable

Note : All biopsy specimen will be stored for 15 (fifteen) days, block and slides for 5 (five) years only from the time of receipt at the laboratory. No request, for any of the above, will be entertained after the due date.

Reference

- i) Rosai and Ackerman's Surgical Pathology.
- ii) Modern Surgical Pathology.


Gulshan Yadav, MD
Consultant Pathologist