

Patient Name	Mrs. KAMLA	Client Name	Lalita Memorial Hospital Pvt. Ltd. (Rewari)	Specimen Received	04/11/2018
Age/Sex	53/F	Client Code	MolQ1652P	Specimen Type	Tissue
Patient ID	011811040148			Collection Date	04/11/2018
Specimen ID	MOLQ/B-1221/18			Report Date	06/11/2018

SURGICAL PATHOLOGY REPORT

GALL BLADDER.

DIAGNOSIS

CHOLECYSTITIS AND CHOLELITHIASIS.

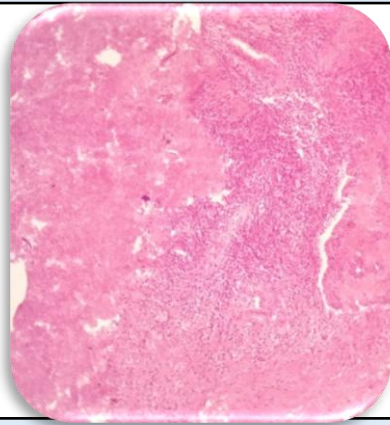

SPECIMEN

Gall Bladder.

GROSS

Received 6.1x2.3cm long gall bladder

Microscopy

1. Section examined shows ulcerative mucosa and Rokitansky-Aschoff sinuses with fibrocollagenous tissue and inflammatory cells.

Note : All biopsy specimen will be stored for 15 (fifteen) days, block and slides for 5 (five) years only from the time of receipt at the laboratory. No request, for any of the above, will be entertained after the due date.

Reference

- i) Rosai and Ackerman's Surgical Pathology.
- ii) Modern Surgical Pathology.

A handwritten signature in black ink, appearing to read 'Gulshan', written over a light blue rectangular background.

**Gulshan Yadav, MD
Consultant Pathologist**