

Patient Name	Mrs. SANGITA W/O DINESH	Client Name	Lalita Memorial Hospital	Specimen Received	04/11/2018
Age/Sex	36/F		Pvt. Ltd. (Rewari)	Specimen Type	Tissue
Patient ID	011811040146	Client Code	MolQ1652P	Collection Date	04/11/2018
Specimen ID	MOLQ/B-1209/18	Ref. Doctor		Report Date	06/11/2018

SURGICAL PATHOLOGY REPORT

ENDOMETRIUM

KINDLY, CO-RELATE CLINICALLY.

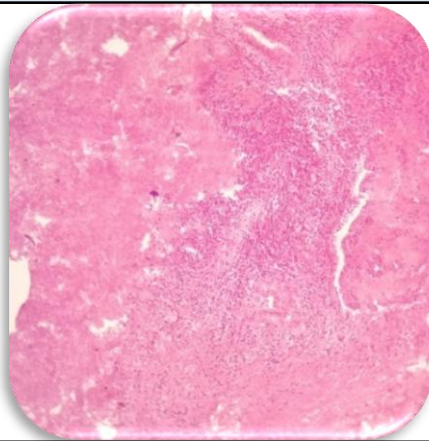

SPECIMEN

Endometrium

GROSS

Received autolyzed multiple greyish white tissue piece.

Microscopy

1. Section examined from autolyzed tissue shows RBCs and stromal cells .
2. No granuloma seen.

Note : All biopsy specimen will be stored for 15 (fifteen) days, block and slides for 5 (five) years only from the time of receipt at the laboratory. No request for any of the above, will be entertained after the due date.

Reference

- i) Rosai and Ackerman's Surgical Pathology.
- ii) Modern Surgical Pathology.

**Gulshan Yadav, MD
Consultant Pathologist**