

Patient Name	Mrs. BIMLA	Client Name	Arban Hospital	Specimen Received	03/11/2018
Age/Sex	65/F	Client Code	MolQ1684P	Specimen Type	Tissue
Patient ID	011811030213	Ref. Doctor		Collection Date	03/11/2018
Specimen ID	MOLQ/B-1204/18			Report Date	12/11/2018

SURGICAL PATHOLOGY REPORT

HYSTERECTOMY

DIAGNOSIS

CHRONIC CERVICITIS

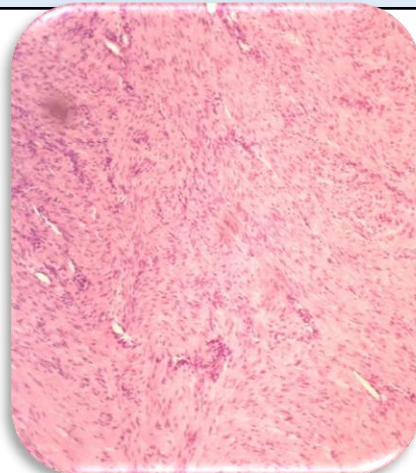

SPECIMEN

Hysterectomy

GROSS

Received 4 greyish white tissue pieces 2x1.5, 2.3x1.9, 2.6x1.4, 2.7x1.9 cms.

Microscopy

Section examined shows

1. Endometrium-endometrial glands not seen
2. Myometrium with muscle bundles
3. Cervix with mononuclear inflammatory cells

Note : All biopsy specimen will be stored for 15 (fifteen) days, block and slides for 5 (five) years only from the time of receipt at the laboratory. No request, for any of the above, will be entertained after the due date.

Reference

- i) Rosai and Ackerman's Surgical Pathology.
- ii) Modern Surgical Pathology.

Gulshan Yadav, MD
Consultant Pathologist