

Patient Name	Mrs. SUMITRA	Client Name	Vedic Hospital	Specimen Received	01/11/2018
Age/Sex	48/F		Gurgaon	Specimen Type	Tissue
Patient ID	011811010137	Client Code	MolQ1492CM	Collection Date	01/11/2018
Specimen ID	MOLQ/B-1199/18	Ref. Doctor		Report Date	03/11/2018

SURGICAL PATHOLOGY REPORT

UTERUS

DIAGNOSIS

LEIOMYOMA

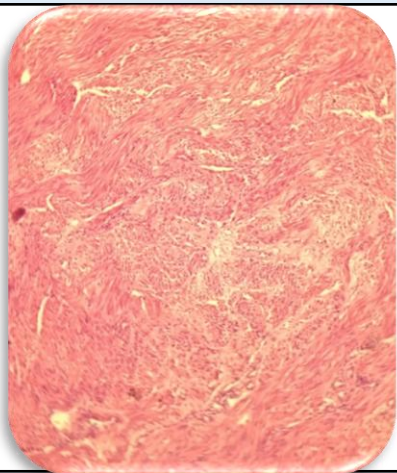

SPECIMEN

Uterus

GROSS

Received 10.1 x 4.2 cm uterus with cervix. Cut section shows 2x2, 1x1 cm fibroid.

Microscopy

Section examined shows

1. Endometrium with proliferative phase
2. Myometrium with muscle bundles
3. Cervix with mononuclear inflammatory cells
4. Fibroid with interlacing muscle bundles

Note : All biopsy specimen will be stored for 15 (fifteen) days, block and slides for 5 (five) years only from the time of receipt at the laboratory. No request ,for any of the above ,will be entertained after the due date.

Reference

- i) Rosai and Ackerman's Surgical Pathology.
- ii) Modern Surgical Pathology.

Gulshan Yadav, MD
Consultant Pathologist