ļ	Patient Name	Mr. BEER PAL	Client Name	Civil Hospital-P	Specimen Received	31/10/2018
1	Age/Sex	38/M		Gurgaon	Specimen Type	Tissue
ļ	Patient ID	011810310262	Client Code	MolQ1681P	Collection Date	31/10/2018
1	Specimen ID	MOLQ/B-1193-18	Ref. Doctor	DR AMANDEEP SARAN	Report Date	02/11/2018

SURGICAL PATHOLOGY REPORT

GALL BLADDER.

DIAGNOSIS

CHOLECYSTITIS AND CHOLELITHIASIS.

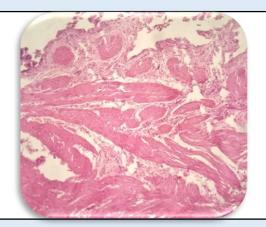

SPECIMEN

Gall Bladder.

GROSS

Received 6.3X0.8CM long gallbladder all ready cut open with stone.

Microscopy

1. Section examined shows ulcerative mucosa and rokitansky aschoff sinus with fibrocollagenous tissue.

Note: All biopsy specimen will be stored for 15 (fifteen)days, block and slides for 5(five) years only from the time of receipt at the laboratory. No request ,for any of the above ,will be entertained after the due date.

Reference

- i) Rosai and Ackerman's Surgical Pathology.
- ii) Modern Surgical Pathology.

Gulshan Yadav, MD Consultant Pathologist

Report generated at MolQ Laboratory, Gurgaon