

Patient Name	Mr. UDIT	Client Name	Civil Hospital-P, Gurgaon	Specimen Received	31/10/2018
Age/Sex	60/M	Client Code	MolQ1681P	Specimen Type	Tissue
Patient ID	011810310238	Ref. Doctor		Collection Date	31/10/2018
Specimen ID	MOLQ/B-1196/18			Report Date	02/10/2018

SURGICAL PATHOLOGY REPORT

TESTIS

DIAGNOSIS

HYDROCELE WITH ATROPIC TESTIS



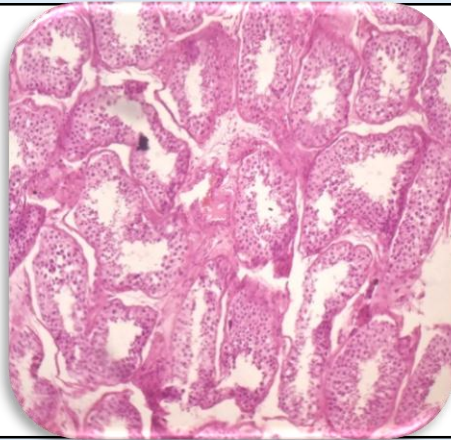

SPECIMEN

Testis

GROSS

Received 6x4.5cm testis with sac 3x3cm.

Microscopy

1. Section examined shows seminiferous tubules with immature spermatogenic cells with supporting cells with spermatids in the lumen with thick basement membrane.
2. Section from the sac shows fibrocollagenous, large number of blood vessel and inflammatory cells.

Note : All biopsy specimen will be stored for 15 (fifteen)days, block and slides for 5(five) years only from the time of receipt at the laboratory. No request ,for any of the above ,will be entertained after the due date.

Reference

- i) Rosai and Ackerman's Surgical Pathology.
- ii) Modern Surgical Pathology.

Gulshan Yadav, MD
Consultant Pathologist