

Patient Name	Mr. MANOJ	Client Name	Civil Hospital-P	Specimen Received	30/10/2018
Age/Sex	33/M		Gurgaon	Specimen Type	Tissue
Patient ID	011810300223	Client Code	MolQ1681P	Collection Date	30/10/2018
Specimen ID	MOLQ/B-1191/18	Ref. Doctor	DR AMANDEEP SAHAN	Report Date	02/10/2018

SURGICAL PATHOLOGY REPORT

SEBACEOUS CYST

DIAGNOSIS

INFECTED SEBACEOUS CYST

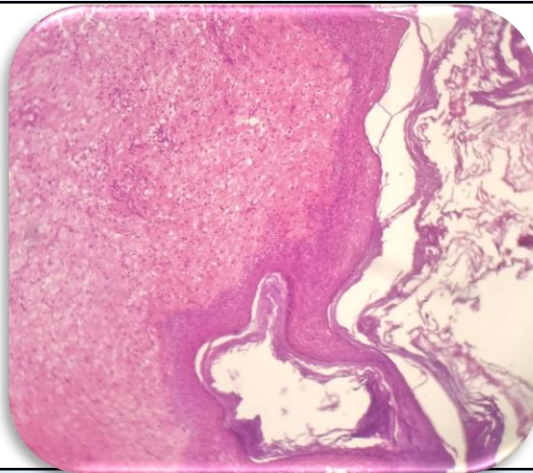

SPECIMEN

Sebaceous cyst

GROSS

Received 4x5cm with skin attached. Cut section shows necrotic material.

Microscopy

1. Section examined shows Squamous lining epithelial with keratin flakes deeper tissue shows fibro collagenous tissue with large number of inflammatory cells (polymorph, lymphocyte).
2. No malignant and no granuloma seen.

Note : All biopsy specimen will be stored for 15 (fifteen)days, block and slides for 5(five) years only from the time of receipt at the laboratory. No request ,for any of the above ,will be entertained after the due date.

Reference

- i) Rosai and Ackerman's Surgical Pathology.
- ii) Modern Surgical Pathology.

Gulshan Yadav, MD
Consultant Pathologist