

Patient Name	Mr. CHAND	Client Name	Brijanand Path Lab	Specimen Received	29/10/2018
Age/Sex	19/M	Client Code	MOLQ1133CM	Specimen Type	Tissue
Patient ID	011810290320	Ref. Doctor		Collection Date	29/10/2018
Specimen ID	MOLQ/B-1183/18			Report Date	31/10/2018

SURGICAL PATHOLOGY REPORT

SYNOVIUM

DIAGNOSIS

**GRANULOMATOUS REACTION
(Tubercular Pathology strongly suspicious)**

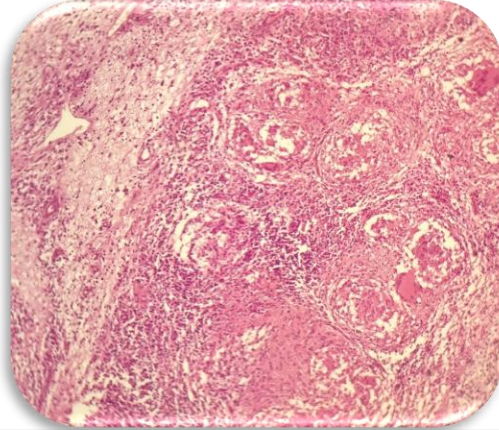

SPECIMEN

Synovium

GROSS

Received multiple greyish white tissue piece.

Microscopy

- Section examined shows epithelioid cells granuloma with lymph nodes and epithelioid cells and multinucleated langerhans giant cells.

Note : All biopsy specimen will be stored for 15 (fifteen)days, block and slides for 5(five) years only from the time of receipt at the laboratory. No request ,for any of the above ,will be entertained after the due date.

Reference

- Rosai and Ackerman's Surgical Pathology.
- Modern Surgical Pathology.

**Gulshan Yadav, MD
Consultant Pathologist**