Patient Name	Mr. VINOD KUMAR	Client Name	Pushpanjali Hospital	Specimen Received	29/10/2018
Age/Sex	47/M		(Rewari)	Specimen Type	Tissue
Patient ID	011810290294	Client Code	MolQ1789CM	Collection Date	29/10/2018
Specimen ID	MOLQ/B-1187-18 -1	Ref. Doctor	DR KULDEEP	Report Date	01/11/2018

SURGICAL PATHOLOGY REPORT
ASCENDING COLON GROWTH BIOPSY

DIAGNOSIS

ADENOCARCINOMA OF ASCENDING COLON



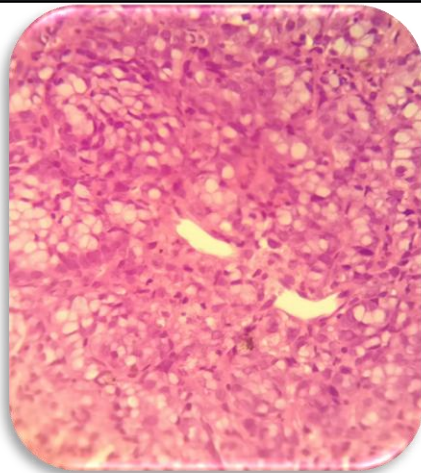

SPECIMEN

Ascending Colon Growth Biopsy

GROSSING

Received multiple greyish white tissue piece.

Microscopy

1. Section examined shows multiple bits of tissue with mucosal lining epithelium with columnar cells and oval nucleus with submucosal glands and inflammatory cells with fibrosis.
2. Few bits shows glands having atypical cells with large nucleus showing anisonucleosis, high N:C ratio, mitosis.

Note : All biopsy specimen will be stored for 15 (fifteen)days, block and slides for 5(five) years only from the time of receipt at the laboratory. No request ,for any of the above ,will be entertained after the due date.

Reference

- i) Rosai and Ackerman's Surgical Pathology.
- ii) Modern Surgical Pathology

Gulshan Yadav, MD
Consultant Pathologist