

<b>Patient Name</b>	<b>Mrs. POOJA</b>	<b>Client Name</b>	Asian Diagnostic Centre,	<b>Specimen Received</b>	29/10/2018
<b>Age/Sex</b>	28/F		New Delhi	<b>Specimen Type</b>	Tissue
<b>Patient ID</b>	011810290189	<b>Client Code</b>	MolQ1300CW	<b>Collection Date</b>	29/10/2018
<b>Specimen ID</b>	MOLQ/B-1185/18	<b>Ref. Doctor</b>	DR KULDEEP	<b>Report Date</b>	31/10/2018

## SURGICAL PATHOLOGY REPORT

### PRODUCT OF CONCEPTION

#### DIAGNOSIS

#### PRODUCT OF CONCEPTION

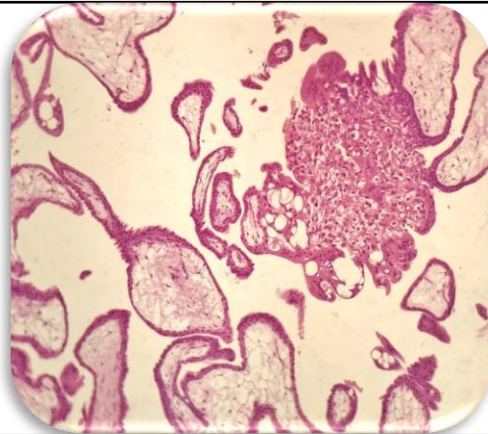

#### SPECIMEN

Product of Conception

#### GROSS

Received multiple greyish white tissue piece.

#### Microscopy

1. Section examined shows trophoblastic cells, villi and decidual cells.
2. No granuloma and no malignant cells seen.

**Note :** All biopsy specimen will be stored for 15 (fifteen) days, block and slides for 5 (five) years only from the time of receipt at the laboratory. No request, for any of the above, will be entertained after the due date.

#### Reference

- i) Rosai and Ackerman's Surgical Pathology.
- ii) Modern Surgical Pathology.

**Gulshan Yadav, MD**  
Consultant Pathologist