

Patient Name	Mrs. SABANA	Client Name	Civil Hospital-P, Gurgaon	Specimen Received	29/10/2018
Age/Sex	30/F	Client Code	MOLQ1133CM	Specimen Type	Tissue
Patient ID	011810290174	Ref. Doctor	DR.SAURABH DESWAL	Collection Date	29/10/2018
Specimen ID	MOLQ/B-1182-18			Report Date	01/11/2018

SURGICAL PATHOLOGY REPORT

GALL BLADDER.

DIAGNOSIS

CHOLECYSTITIS AND CHOLELITHIASIS.

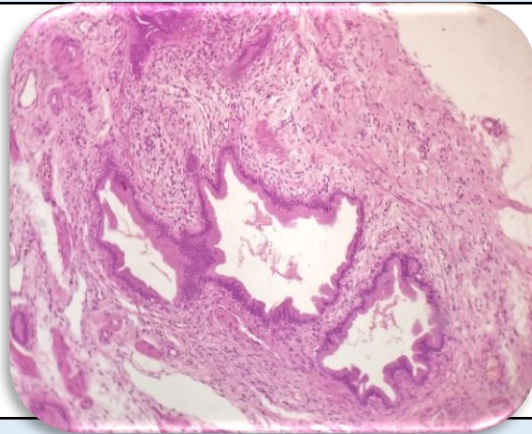

SPECIMEN

Gall Bladder.

GROSS

Received 5.3x2.3 long gall bladder cut section shows stone .

Microscopy

1. Section examined shows ulcerative mucosa and rokitansky aschoff sinus with fibrocollagenous tissue.

Note : All biopsy specimen will be stored for 15 (fifteen)days, block and slides for 5(five) years only from the time of receipt at the laboratory. No request ,for any of the above ,will be entertained after the due date.

Reference

- i) Rosai and Ackerman's Surgical Pathology.
- ii) Modern Surgical Pathology.

Gulshan Yadav, MD
Consultant Pathologist