

Patient Name	Mrs. SANTOSH	Client Name	Pushpanjali Hospital	Specimen Received	26/10/2018
Age/Sex	57/F		(Rewari)	Specimen Type	Tissue
Patient ID	011810260272	Client Code	MolQ1300CW	Collection Date	26/10/2018
Specimen ID	MOLQ/B-1177-18	Ref. Doctor	DR.KULDEEP	Report Date	29/10/2018

SURGICAL PATHOLOGY REPORT

GALL BLADDER.

DIAGNOSIS

CHOLECYSTITIS AND CHOLELITHIASIS.

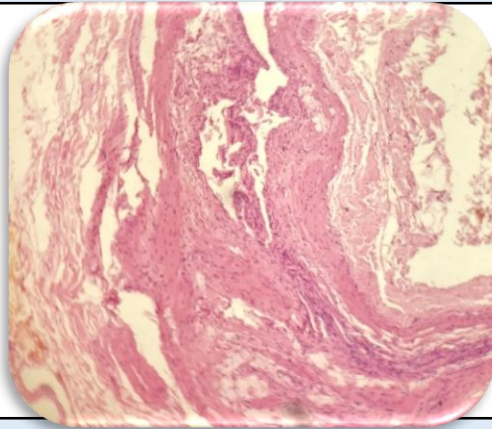

SPECIMEN

Gall Bladder.

GROSS

Received 5x3.1cm long gallbladder cut section shows tiny stone.

Microscopy

1. Section examined shows ulcerative mucosa and Rokitansky-Aschoff sinuses with fibrocollagenous tissue.

Note : All biopsy specimen will be stored for 15 (fifteen) days, block and slides for 5 (five) years only from the time of receipt at the laboratory. No request, for any of the above, will be entertained after the due date.

Reference

- i) Rosai and Ackerman's Surgical Pathology.
- ii) Modern Surgical Pathology.

**Gulshan Yadav, MD
Consultant Pathologist**