

Patient Name	Mrs. NIVEDITA SINGH	Client Name	Pushpanjali Hospital	Specimen Received	26/10/2018
Age/Sex	47/F		(Rewari)	Specimen Type	Tissue
Patient ID	011810260267	Client Code	MolQ1789CM	Collection Date	26/10/2018
Specimen ID	MOLQ/B-1174/18	Ref. Doctor	DR.KIRAN	Report Date	30/10/2018

SURGICAL PATHOLOGY REPORT

UTERUS

DIAGNOSIS

LEIOMYOMA

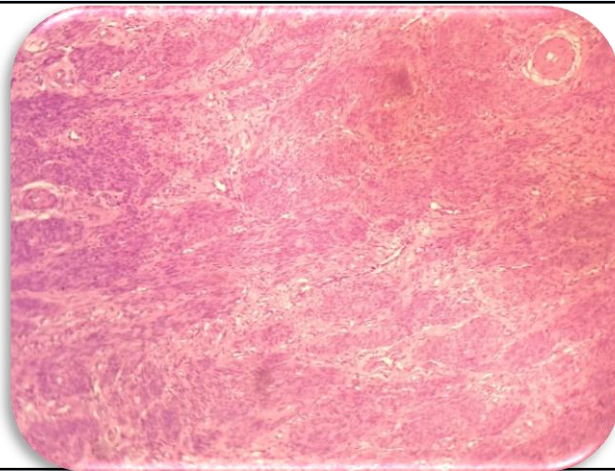

SPECIMEN

Uterus

GROSS

Received 10.3x3.9cm uterus with cervix with bilateral tubes all ready cut open.1x1cm fibroid.

Microscopy

Section examined shows Squamous Endometrium with proliferative phase.
Myometrium with superficial adenomyosis.
Cervix with mononuclear inflammatory.
Fibroid inter lacing muscle bundle.
Bilateral tube unremarkable.

Note : All biopsy specimen will be stored for 15 (fifteen)days, block and slides for 5(five) years only fr receipt at the laboratory. No request ,for any of the above ,will be entertained after the due date

Reference

- i) Rosai and Ackerman's Surgical Pathology.
- ii) Modern Surgical Pathology.

Gulshan
Gulshan Yadav, MD
Consultant Pathologist