

Patient Name	Mrs. RENU	Client Name	Lifeaid Wellness Centre	Specimen Received	24/10/2018
Age/Sex	35/F		Gurgaon	Specimen Type	Tissue
Patient ID	011810240301	Client Code	MolQ1476CM	Collection Date	24/10/2018
Specimen ID	MOLQ/B-1165-18	Ref. Doctor		Report Date	30/10/2018

SURGICAL PATHOLOGY REPORT

RIGHT TUMOR MASS WITH HEMOPERITONIUM AND FALLOPIAN TUBE

DIAGNOSIS

SIMPLE OVARIAN CYST WITH BLOOD CLOT

Advised: As, no trophoblastic cells seen. Kindly, rule out any ectopic pregnancy by clinical and radiological co-relation.

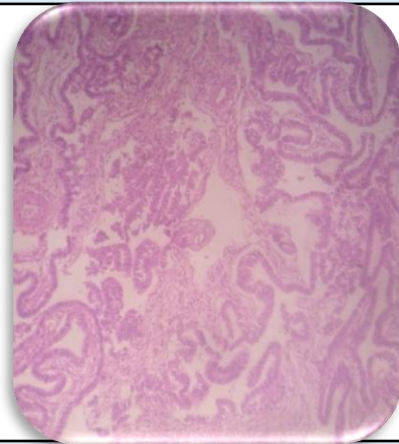

SPECIMEN

Right Tumor mass with Hemoperitonium and fallopian tube

GROSS

Received 5x2 cm ovary with tube with multiple greyish white tissue piece, 5x2 cm in aggregate.

Microscopy

1. Section examined shows cyst lined by cuboidal lining epithelium and stromal cells. Tube is unremarkable.
2. Section also shows blood clot.
3. No granuloma and no malignant cells seen.
4. No trophoblastic cells seen.

Note : All biopsy specimen will be stored for 15 (fifteen) days, block and slides for 5 (five) years only from the time of receipt at the laboratory. No request for any of the above ,will be entertained after the due date.

Reference

- i) Rosai and Ackerman's Surgical Pathology.
- ii) Modern Surgical Pathology.

Gulshan Yadav, MD
Consultant Pathologist