

Patient Name	Miss. SONIYA	Client Name	Civil Hospital, Gurgaon	Specimen Received	25/10/2018
Age/Sex	16/F	Client Code	MolQ1681P	Specimen Type	Tissue
Patient ID	011810250226	Ref. Doctor		Collection Date	25/10/2018
Specimen ID	MOLQ/B-1170/18			Report Date	30/10/2018

SURGICAL PATHOLOGY REPORT

Dermoid cyst scalp

DIAGNOSIS

SEBACEOUS CYST

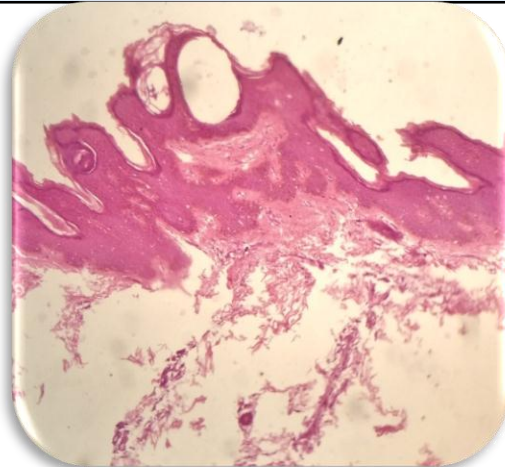

SPECIMEN

Dermoid cyst scalp

GROSS

Received 4x2.8cm long greyish white tissue piece cut section shows cheese material .

Microscopy

1. Section examined shows squamous lining epithelial with dermal tissue with keratin flakes, glands and hair follicles.
2. No malignant and no granuloma seen.

Note : All biopsy specimen will be stored for 15 (fifteen)days, block and slides for 5(five) years only from the time of receipt at the laboratory. No request ,for any of the above ,will be entertained after the due date.

Reference

- i) Rosai and Ackerman's Surgical Pathology.
- ii) Modern Surgical Pathology.

Gulshan Yadav, MD
Consultant Pathologist