

Patient Name	Mrs. ANGURI DEVI	Client Name	Soni Diagnostic,	Specimen Received	25/10/2018
Age/Sex	77/F		Gurgaon	Specimen Type	Tissue
Patient ID	011810250068	Client Code	MOLQ1082C	Collection Date	25/10/2018
Specimen ID	MOLQ/B-1168/18	Ref. Doctor		Report Date	29/10/2018

SURGICAL PATHOLOGY REPORT

Rectal Carcinoma?

DIAGNOSIS

**ACUTE ON CHRONIC INFLAMMATION WITH GRANULATION TISSUE
Advised: Deeper Biopsy**

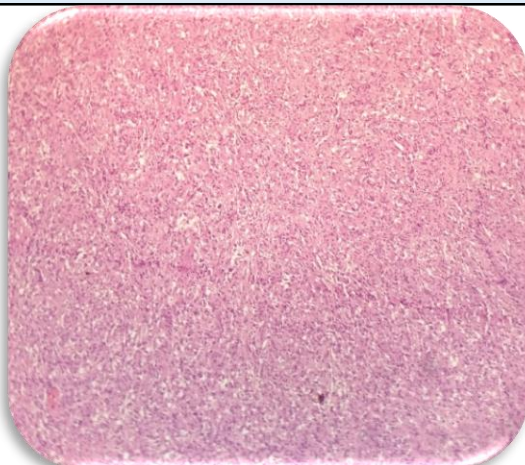

SPECIMEN

Rectal Carcinoma

GROSS

Received multiple greyish white tissue piece.

Microscopy

1. Section examined shows few submucosal glands having columnar lining epithelial with round to oval nucleus.
2. Section also shows large number of lymphocyte, histiocytes, polymorphs with blood vessels.

Note : All biopsy specimen will be stored for 15 (fifteen) days, block and slides for 5 (five) years only from the time of receipt at the laboratory. No request ,for any of the above ,will be entertained after the due date.

Reference

- i) Rosai and Ackerman's Surgical Pathology.
- ii) Modern Surgical Pathology.

**Gulshan Yadav, MD
Consultant Pathologist**