

| | | | | | |
|---------------------|----------------|--------------------|-------------------|--------------------------|------------|
| Patient Name | Mr. TEJ SINGH | Client Name | Civil Hospital-P | Specimen Received | 22/10/2018 |
| Age/Sex | 43/M | Client Code | MolQ1681P | Specimen Type | Tissue |
| Patient ID | 011810220202 | Ref. Doctor | DR.SAURABH DESWAL | Collection Date | 22/10/2018 |
| Specimen ID | MOLQ/B-1161-18 | | | Report Date | 29/10/2018 |

SURGICAL PATHOLOGY REPORT

RIGHT UPPER ARM

DIAGNOSIS

BENIGN MESENCHYMAL LESION

Differential Diagnosis: Benign fibrous histiocytoma / Epithelioid Histiocytoma.



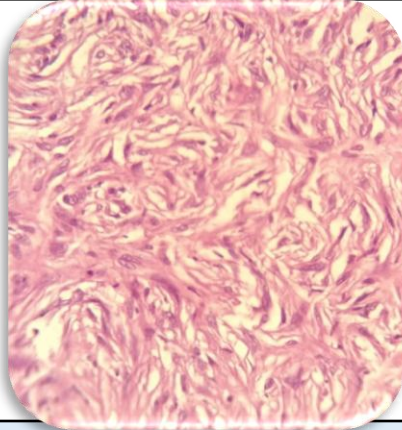

SPECIMEN

Right Upper Arm

GROSSING

Received 1x1cm greyish white tissue piece.

Microscopy

1. Section examined shows squamous lining epithelium with round to oval nucleus.
2. Stroma shows fibro collagenous tissue with well encapsulated tumor mass composed of rounded histiocytes of varying size and spindle shaped cells with elongate nuclei arranged in diffused pattern.

Note : All biopsy specimen will be stored for 15 (fifteen)days, block and slides for 5(five) years only from the time of receipt at the laboratory. No request ,for any of the above ,will be entertained after the due date.

Reference

- i) Rosai and Ackerman's Surgical Pathology.
- ii) Modern Surgical Pathology

Gulshan Yadav, MD
Consultant Pathologist