

<b>Patient Name</b>	Mrs. SAVITRI DEVI	<b>Client Name</b>	Arban Hospital,	<b>Specimen Received</b>	23/10/2018
<b>Age/Sex</b>	46/F		Nuh	<b>Specimen Type</b>	Tissue
<b>Patient ID</b>	011810230240	<b>Client Code</b>	MolQ1684P	<b>Collection Date</b>	23/10/2018
<b>Specimen ID</b>	MOLQ/B-1164-18	<b>Ref. Doctor</b>		<b>Report Date</b>	25/10/2018

## SURGICAL PATHOLOGY REPORT

### GALL BLADDER.

#### DIAGNOSIS

**CHOLECYSTITIS AND CHOLELITHIASIS.**

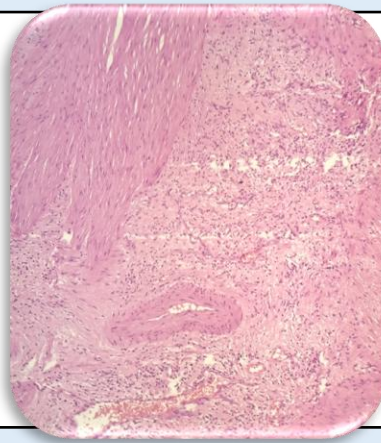

#### SPECIMEN

Gall Bladder.

#### GROSS

Received 3x1.8cm long gall bladder with stone.

#### Microscopy

1. Section examined shows ulcerative mucosa and Rokitansky-Aschoff sinuses with fibrocollagenous tissue.

**Note :** All biopsy specimen will be stored for 15 (fifteen) days, block and slides for 5 (five) years only from the time of receipt at the laboratory. No request, for any of the above, will be entertained after the due date.

#### Reference

- i) Rosai and Ackerman's Surgical Pathology.
- ii) Modern Surgical Pathology.

**Gulshan Yadav, MD**  
Consultant Pathologist