

| | | | | | |
|---------------------|-------------------|--------------------|-----------------|--------------------------|------------|
| Patient Name | Mrs. GARGI SHARMA | Client Name | Arban Hospital, | Specimen Received | 23/10/2018 |
| Age/Sex | 46/F | | Nuh | Specimen Type | Tissue |
| Patient ID | 011810230240 | Client Code | MolQ1684P | Collection Date | 23/10/2018 |
| Specimen ID | MOLQ/B-1164-18 | Ref. Doctor | | Report Date | 25/10/2018 |

SURGICAL PATHOLOGY REPORT

GALL BLADDER.

DIAGNOSIS

CHOLECYSTITIS AND CHOLELITHIASIS.

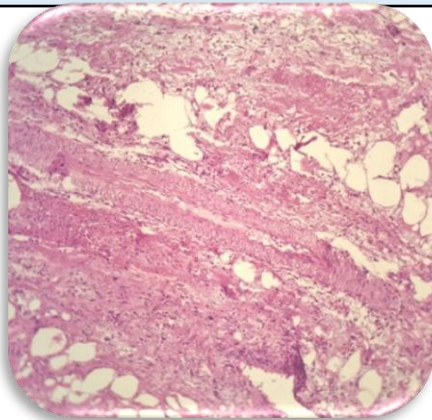

SPECIMEN

Gall Bladder.

GROSS

Received 3x1.8cm long gall bladder with stone.

Microscopy

- Section examined shows ulcerative mucosa and Rokitansky-Aschoff sinuses with fibrocollagenous tissue.

Note : All biopsy specimen will be stored for 15 (fifteen) days, block and slides for 5 (five) years only from the time of receipt at the laboratory. No request, for any of the above, will be entertained after the due date.

Reference

- Rosai and Ackerman's Surgical Pathology.
- Modern Surgical Pathology.

Gulshan Yadav, MD
Consultant Pathologist