

Patient Name	Mr. NAVEEN	Client Name	Shri Balaji Multispeciality	Specimen Received	23/10/2018
Age/Sex	32/M		Hospital-Gurgaon	Specimen Type	Tissue
Patient ID	011810230031	Client Code	MolQ1269CM	Collection Date	23/10/2018
Specimen ID	MOLQ/B-1162/18	Ref. Doctor		Report Date	25/10/2018

SURGICAL PATHOLOGY REPORT

pilonidal sinus

DIAGNOSIS

NON SPECIFIC INFLAMMATION

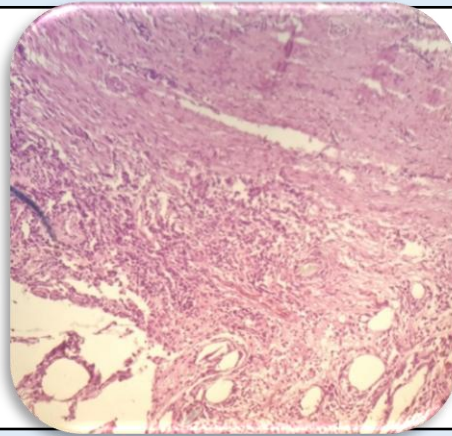

SPECIMEN

pilonidal sinus

GROSSING

Received 5x3cm greyish white tissue piece with skin with track

Microscopy

1. Section examined shows squamous epithelial with round nucleus.
2. Deeper tissue shows fibrocollagenous cells ,blood vessels with inflammatory cells.
3. No malignant and no granuloma seen

Note : All biopsy specimen will be stored for 15 (fifteen)days, block and slides for 5(five) years only from the time of receipt at the laboratory. No request ,for any of the above ,will be entertained after the due date.

Reference

- i) Rosai and Ackerman's Surgical Pathology.
- ii) Modern Surgical Pathology

Gulshan Yadav, MD
Consultant Pathologist