

Patient Name	Mr. PRADEEP	Client Name	Prime Ultrasound &	Specimen Received	18/10/2018
Age/Sex	17/M		Diagnostic Centre, Gurgaon	Specimen Type	Tissue
Patient ID	011810180011	Client Code	MolQ1491P	Collection Date	18/10/2018
Specimen ID	MOLQ/B-1142/18	Ref. Doctor		Report Date	22/10/2018

SURGICAL PATHOLOGY REPORT

APPENDIX.

DIAGNOSIS

ACUTE APPENDICITIS.

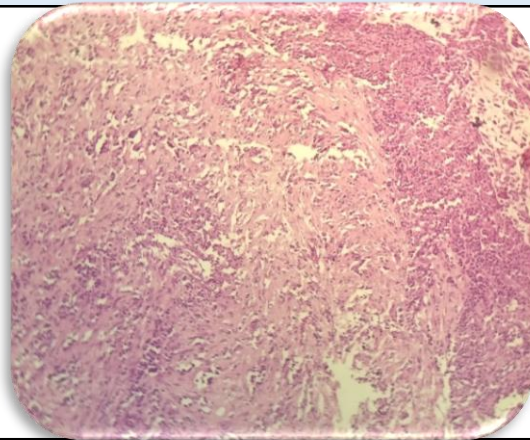

SPECIMEN

Appendix.

GROSS

Received 4x2 cm long appendix cut section shows fecolith .

Microscopy

1. Section examined shows lymphoid follicles with ulcerative mucosa.
2. Deeper tissue shows inflammatory cells.

Note : All biopsy specimen will be stored for 15 (fifteen)days, block and slides for 5(five) years only from the time of receipt at the laboratory. No request ,for any of the above ,will be entertained after the due date.

Reference

- i) Rosai and Ackerman's Surgical Pathology.
- ii) Modern Surgical Pathology.

**Gulshan Yadav, MD
Consultant Pathologist**