

Patient Name	Mr. NARENDER	Client Name	Lifeaid Wellness Centre)	Specimen Received	17/10/2018
Age/Sex	27 Years/Male	Client Code	MolQ1476CM	Specimen Type	Tissue
Patient ID	011810170153	Ref. Doctor		Collection Date	17/10/2018
Specimen ID	MOLQ/B-1137/18			Report Date	22/10/2018

SURGICAL PATHOLOGY REPORT

APPENDIX.

DIAGNOSIS

ACUTE APPENDICITIS.

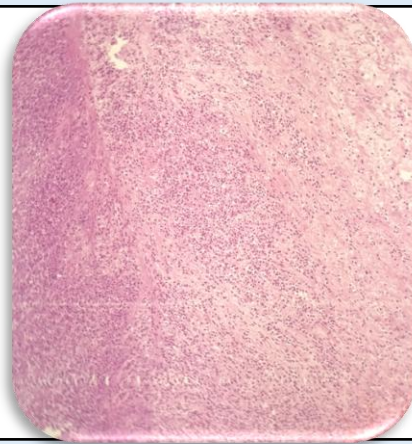

SPECIMEN

Appendix.

GROSS

Received 8.5x1.2 cm long appendix .Cut section shows fecolith

Microscopy

1. Section examined shows lymphoid follicles with ulcerative mucosa.
2. Deeper tissue shows inflammatory cells.

Note : All biopsy specimen will be stored for 15 (fifteen)days, block and slides for 5(five) years only from the time of receipt at the laboratory. No request ,for any of the above ,will be entertained after the due date.

Reference

- i) Rosai and Ackerman's Surgical Pathology.
- ii) Modern Surgical Pathology.

Gulshan Yadav, MD
Consultant Pathologist