

Patient Name	Mrs. MITHLESH	Client Name	C/O LEELAWATI HOSPITAL	Specimen Received	03/10/2018
Age/Sex	50/F		AGRA	Specimen Type	Tissue
Patient ID	011810030022	Client Code	Walk-in	Collection Date	03/10/2018
Specimen ID	MOLQ/IHC-28/10/2018	Ref. Doctor		Report Date	15/10/2018

SURGICAL PATHOLOGY REPORT
DUCTAL CELL CARCINOMA, STAGE III

DIAGNOSIS

Estrogen Receptor α - Positive
Progesterone Receptor- Positive
Her-2/neu- Negative

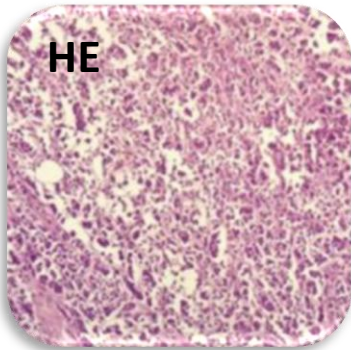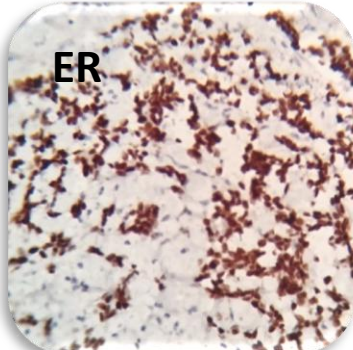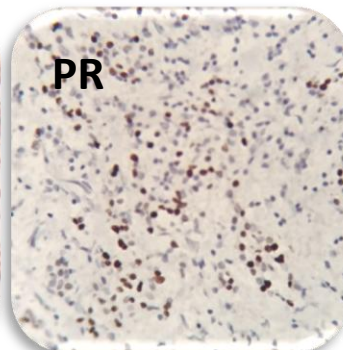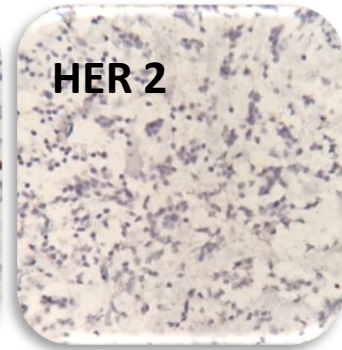

Microscopic Findings:

Estrogen Receptor α (ER)

% Cells immunoreactive –80%
Intensity- +3
Internal control-Positive
Interpretation-Positive

Progesterone Receptor (PR)

% Cells immunoreactive – 30%
Intensity- +2
Internal control-Positive
Interpretation-Positive

Her-2/neu

% Cells immunoreactive – 00%
Intensity- 00
Internal control-Positive
Interpretation-Negative

SPECIMEN

ModifiedRadicalMastectomy(MRM)
LeftBreast.

Results Estrogen Receptor α - Positive
Progesterone Receptor- Positive
Her-2/neu-Negative

Reference

- i) Rosai and Ackerman's Surgical Pathology.
- ii) Modern Surgical Pathology.

Gulshan Yadav, MD
Consultant Pathologist