

Patient Name	Mr. RAM SWAROOP	Client Name	Pushpanjali Hospital (Rewari)	Specimen Received	23/09/2018
Age/Sex	45/M	Client Code	MolQ1681P	Specimen Type	Tissue
Patient ID	011809230212	Ref. Doctor	DR KULDEEP	Collection Date	23/09/2018
Specimen ID	MOLQ/B-1027/18			Report Date	26/09/2018

SURGICAL PATHOLOGY REPORT

APPENDIX.

DIAGNOSIS

ACUTE APPENDICITIS.



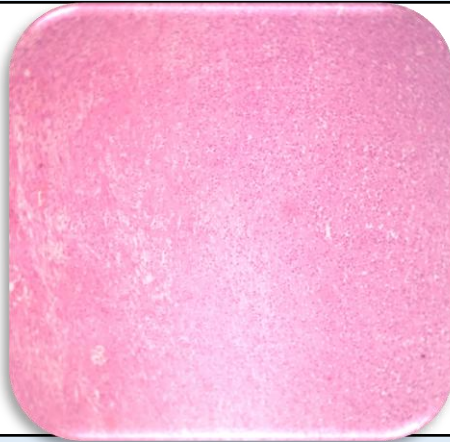

SPECIMEN

Appendix.

GROSS

Received multiple tissue piece 5x2 cm in aggregate already cut open.

Microscopy

1. Section examined shows lymphoid follicles with ulcerative mucosa.
2. Deeper tissue shows inflammatory cells.

Note : All biopsy specimen will be stored for 15 (fifteen) days, block and slides for 5 (five) years only from the time of receipt at the laboratory. No request, for any of the above, will be entertained after the due date.

Reference

- i) Rosai and Ackerman's Surgical Pathology.
- ii) Modern Surgical Pathology.

**Gulshan Yadav, MD
Consultant Pathologist**