

<b>Patient Name</b>	<b>Mrs. RENU</b>	<b>Client Name</b>	Tilak Hospital	<b>Specimen Received</b>	20/09/2018
<b>Age/Sex</b>	50/F	<b>Client Code</b>	MOLQ1087P	<b>Specimen Type</b>	Tissue
<b>Patient ID</b>	011809200293	<b>Ref. Doctor</b>		<b>Collection Date</b>	20/09/2018
<b>Specimen ID</b>	MOLQ/B-1015/18			<b>Report Date</b>	24/09/2018

## SURGICAL PATHOLOGY REPORT

### CERVICAL POLYP

#### DIAGNOSIS

**ENDOCERVICAL POLYP**

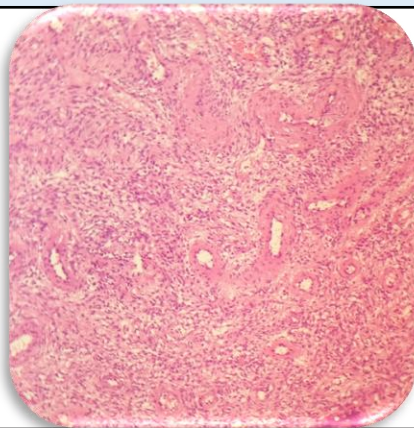

#### SPECIMEN

Cervical Polyp

#### GROSSING

Received 1x1cm greyish white tissue piece.

#### Microscopy

1. Section examined shows endocervical glands with lining epithelium and inflammatory cells.

**Note :** All biopsy specimen will be stored for 15 (fifteen)days, block and slides for 5(five) years only from the time of receipt at the laboratory. No request ,for any of the above ,will be entertained after the due date.

#### Reference

- i) Rosai and Ackerman's Surgical Pathology.
- ii) Modern Surgical Pathology

**Gulshan Yadav, MD**  
Consultant Pathologist