

Patient Name	Mr. JAGDISH YADAV	Client Name	Yadav Lab-B	Specimen Received	20/09/2018
Age/Sex	55/F		Bhiwari	Specimen Type	Tissue
Patient ID	011809200201	Client Code	MOLQ1095CM	Collection Date	20/09/2018
Specimen ID	MOLQ/B-1011/18	Ref. Doctor	DR RAJESH YADAV	Report Date	28/09/2018

SURGICAL PATHOLOGY REPORT
SWELLING OVER RIGHT DELTOID AREA

DIAGNOSIS

LIPOMA

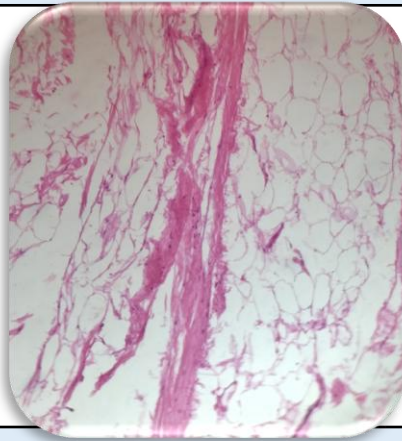

SPECIMEN

Swelling over Right Deltoid area

GROSSING

Received 3x4 cm yellowish tissue piece.

Microscopy

1. Section examined shows mature adipose tissue with fibro collagenous tissue.
2. No granuloma seen.
3. No malignant cells seen.

Note : All biopsy specimen will be stored for 15 (fifteen) days, block and slides for 5 (five) years only from the time of receipt at the laboratory. No request, for any of the above, will be entertained after the due date.

Reference

- i) Rosai and Ackerman's Surgical Pathology.
- ii) Modern Surgical Pathology

Gulshan Yadav, MD
Consultant Pathologist