

<b>Patient Name</b>	<b>Mr. NIRANJAN</b>	<b>Client Name</b>	Civil Hospital-P	<b>Specimen Received</b>	19/09/2018
<b>Age/Sex</b>	31/F	<b>Client Code</b>	MolQ1681P	<b>Specimen Type</b>	Tissue
<b>Patient ID</b>	011809190302	<b>Ref. Doctor</b>		<b>Collection Date</b>	19/09/2018
<b>Specimen ID</b>	MOLQ/B-1007/18			<b>Report Date</b>	22/09/2018

**SURGICAL PATHOLOGY REPORT**  
**GANGLION EXCISION**

**DIAGNOSIS**

**GANGLION**

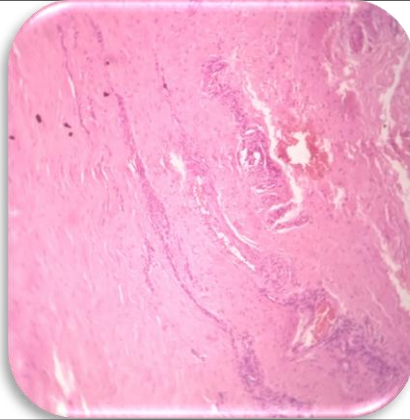

**SPECIMEN**

Ganglion Excision

**GROSSING**

Received 2x3 cm greyish white tissue piece. E/A

**Microscopy**

1. Section examined shows nerve bundles having plump oval nucleus, fibrocollagenous tissue, blood vessel, mature adipose cells.
2. No granuloma seen.
3. No malignant cells seen.

**Note :** All biopsy specimen will be stored for 15 (fifteen)days, block and slides for 5(five) years only from the time of receipt at the laboratory. No request ,for any of the above ,will be entertained after the due date.

**Reference**

- i) Rosai and Ackerman's Surgical Pathology.
- ii) Modern Surgical Pathology

**Gulshan Yadav, MD**  
**Consultant Pathologist**