

Patient Name	Mr. OM PARKASH	Client Name	Pushpanjali Hospital	Specimen Received	16/09/2018
Age/Sex	55/M		(Rewari)	Specimen Type	Tissue
Patient ID	011809160278	Client Code	MolQ1681P	Collection Date	16/09/2018
Specimen ID	MOLQ/B-985/18	Ref. Doctor	DR KULDEEP	Report Date	17/09/2018

SURGICAL PATHOLOGY REPORT

APPENDIX.

DIAGNOSIS

ACUTE APPENDICITIS.

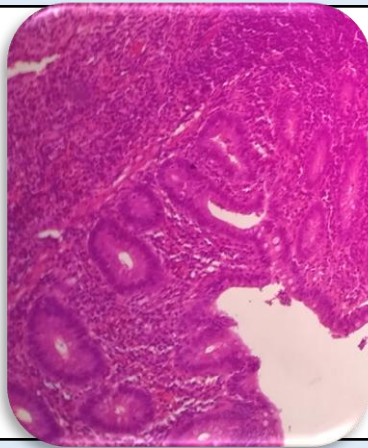

SPECIMEN

Appendix.

GROSS

Received 6x2.3 cm long appendix. Cut section shows fecolith

Microscopy

1. Section examined shows lymphoid follicles with ulcerative mucosa.
2. Deeper tissue shows inflammatory cells.

Note : All biopsy specimen will be stored for 15 (fifteen) days, block and slides for 5 (five) years only from the time of receipt at the laboratory. No request, for any of the above, will be entertained after the due date.

Reference

- i) Rosai and Ackerman's Surgical Pathology.
- ii) Modern Surgical Pathology.

**Gulshan Yadav, MD
Consultant Pathologist**