

Patient Name	Mrs. LAXMI	Client Name	Brijanand Path Lab	Specimen Received	16/09/2018
Age/Sex	36/F	Client Code	MOLQ1133CM	Specimen Type	Tissue
Patient ID	011809160008	Ref. Doctor		Collection Date	16/09/2018
Specimen ID	MOLQ/B-977/18			Report Date	19/09/2018

SURGICAL PATHOLOGY REPORT

UTERUS

DIAGNOSIS

CHRONIC CERVICITIS



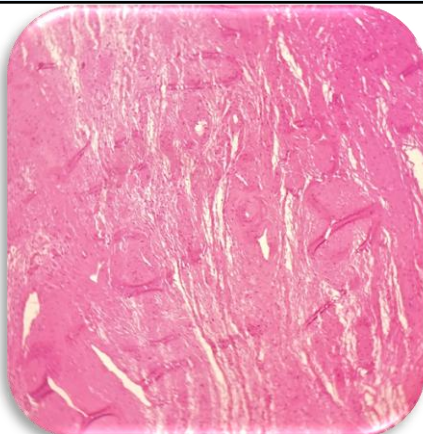

SPECIMEN

Uterus

GROSS

Received 9x4.2 cm uterus with cervix

Microscopy

Section examined shows

Endometrium with proliferative phase

Myometrium with muscle bundles

Cervix with mononuclear inflammatory cells

Note : All biopsy specimen will be stored for 15 (fifteen)days, block and slides for 5(five) years only from the time of receipt at the laboratory. No request ,for any of the above ,will be entertained after the due date.

Reference

- i) Rosai and Ackerman's Surgical Pathology.
- ii) Modern Surgical Pathology.

Gulshan Yadav, MD
Consultant Pathologist