

Patient Name	Mrs. REKHA DEVI	Client Name	Uttam Diagnostics, Agra	Specimen Received	13/09/2018
Age/Sex	45/F			Specimen Type	Tissue
Patient ID	011809130004	Client Code	MolQ1359CM	Collection Date	13/09/2018
Specimen ID	MOLQ/B-968-18	Ref. Doctor		Report Date	17/09/2018

SURGICAL PATHOLOGY REPORT

GALL BLADDER.

DIAGNOSIS

CHOLECYSTITIS AND CHOLELITHIASIS.

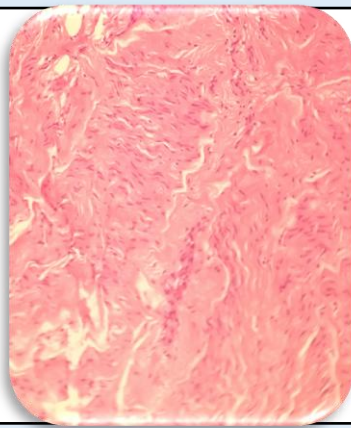

SPECIMEN

Gall Bladder.

GROSS

Received 7x3.8 cm long gall bladder.

Microscopy

1. Section examined shows ulcerative mucosa and rokitansky aschoff sinus with fibrocollagenous tissue.

Note : All biopsy specimen will be stored for 15 (fifteen)days, block and slides for 5(five) years only from the time of receipt at the laboratory. No request ,for any of the above ,will be entertained after the due date.

Reference

- i) Rosai and Ackerman's Surgical Pathology.
- ii) Modern Surgical Pathology.

A handwritten signature in black ink, appearing to read 'Gulshan', written over a light blue rectangular background.

Gulshan Yadav, MD
Consultant Pathologist