

Patient Name	Mrs. FIRDOOSH	Client Name	Arban Hospital	Specimen Received	12/09/2018
Age/Sex	26/F	Client Code	MolQ1684P	Specimen Type	Tissue
Patient ID	011809120338	Ref. Doctor		Collection Date	12/09/2018
Specimen ID	MOLQ/B-963/18			Report Date	15/09/2018

SURGICAL PATHOLOGY REPORT

ENDOCERVICITIS

DIAGNOSIS

CHRONIC CERVICITIS

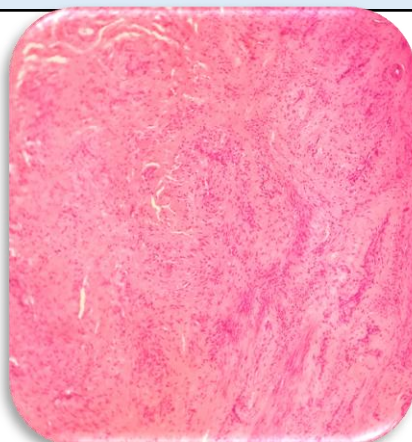

SPECIMEN

Endocervicitis

GROSS

Received two tissue piece 1x1cm, 2x2 cm greyish white tissue piece.

Microscopy

- Section prepared from sample received shows ectocervix with endometrial glands with fibro collagenous deeper tissue and mononuclear inflammatory cells.

Note : All biopsy specimen will be stored for 15 (fifteen) days, block and slides for 5 (five) years only from the time of receipt at the laboratory. No request ,for any of the above ,will be entertained after the due date.

Reference

- Rosai and Ackerman's Surgical Pathology.
- Modern Surgical Pathology.

Gulshan Yadav, MD
Consultant Pathologist