

Patient Name	Mr. VED PARKASH	Client Name	Pushpanjali Hospital	Specimen Received	11/09/2018
Age/Sex	64/M		(Rewari)	Specimen Type	Tissue
Patient ID	011809110374	Client Code	MolQ1789CM	Collection Date	11/09/2018
Specimen ID	MOLQ/B-952/18	Ref. Doctor	DR S P YADAV	Report Date	17/09/2018

SURGICAL PATHOLOGY REPORT

PROSTATE BIOPSY

DIAGNOSIS

PROSTATIC ADENOCARCINOMA. GLEASONS SCORE 6

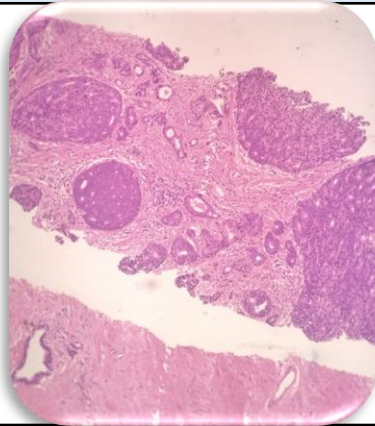

SPECIMEN

Prostate Biopsy

Microscopy

Histologic Type

Adenocarcinoma

Histologic Grade

Gleason Pattern

Primary (Predominant) Pattern

Grade 3

Secondary Pattern

Grade 3

GROSSING

Received six pieces of 1x1cm greyish white tissue piece.

Total Gleason Score: 6

Periprostatic Fat Invasion:

Not identified

Seminal Vesicle Invasion:

Not identified

Lymph-Vascular Invasion

Not present

Perineural Invasion

Not present

Note : All biopsy specimen will be stored for 15 (fifteen)days, block and slides for 5(five) years only from the time of receipt at the laboratory. No request ,for any of the above ,will be entertained after the due date.

Reference

- i) Rosai and Ackerman's Surgical Pathology.
- ii) Modern Surgical Pathology.
- iii) Shafers, 7th edition

Gulshan Yadav, MD
Consultant Pathologist