

Patient Name	Mr. ROBIN	Client Name	Civil Hospital-P	Specimen Received	12/09/2018
Age/Sex	15/m	Client Code	MolQ1681P	Specimen Type	Tissue
Patient ID	011809120301	Ref. Doctor		Collection Date	12/09/2018
Specimen ID	MOLQ/B-966/18			Report Date	15/09/2018

SURGICAL PATHOLOGY REPORT

APPENDIX.

DIAGNOSIS

ACUTE APPENDICITIS.

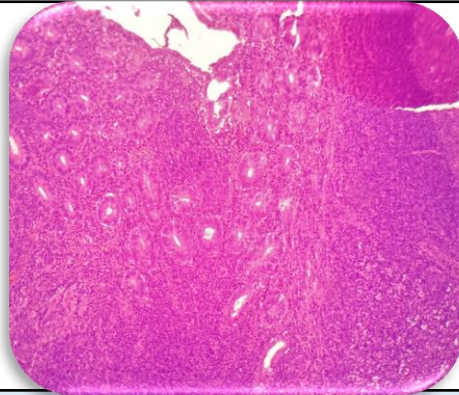

SPECIMEN

Appendix.

GROSS

Received 7.5x1.9cm long appendix.

Microscopy

1. Section examined shows lymphoid follicles with ulcerative mucosa.
2. Deeper tissue shows inflammatory cells.

Note : All biopsy specimen will be stored for 15 (fifteen) days, block and slides for 5 (five) years only from the time of receipt at the laboratory. No request, for any of the above, will be entertained after the due date.

Reference

- i) Rosai and Ackerman's Surgical Pathology.
- ii) Modern Surgical Pathology.

**Gulshan Yadav, MD
Consultant Pathologist**