

Patient Name	Mr. RAJIV SHARMA	Client Name	Shri Balaji Multispeciality	Specimen Received	12/09/2018
Age/Sex	30/m		Hospital-Gurgaon	Specimen Type	Tissue
Patient ID	011809120293	Client Code	MolQ1269CM	Collection Date	12/09/2018
Specimen ID	MOLQ/B-965-18	Ref. Doctor		Report Date	54/09/2018

SURGICAL PATHOLOGY REPORT

GALL BLADDER.

DIAGNOSIS

CHOLECYSTITIS AND CHOLELITHIASIS.

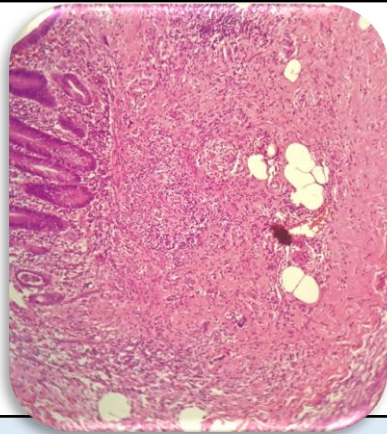

SPECIMEN

Gall Bladder.

GROSS

Received 6x2cm greyish white tissue piece.

Microscopy

1. Section examined shows ulcerative mucosa and Rokitansky-Aschoff sinuses with fibrocollagenous tissue.

Note : All biopsy specimen will be stored for 15 (fifteen) days, block and slides for 5 (five) years only from the time of receipt at the laboratory. No request, for any of the above, will be entertained after the due date.

Reference

- i) Rosai and Ackerman's Surgical Pathology.
- ii) Modern Surgical Pathology.

Gulshan Yadav, MD
Consultant Pathologist