Patient Name	Mr. AJAY	Client Name	Vedic Hospital,	Specimen Received	12/09/2018
Age/Sex	20M	Client Code	MolQ1492CM	Specimen Type	Tissue
Patient ID	011809120282	Ref. Doctor		Collection Date	12/09/2018
Specimen ID	MOLQ/B-960/18			Report Date	15/09/2018

SURGICAL PATHOLOGY REPORT
TUMOR SOFT TISSUE COCCYGEAL AREA

DIAGNOSIS

BENIGN HYPERKERATOTIC LESION



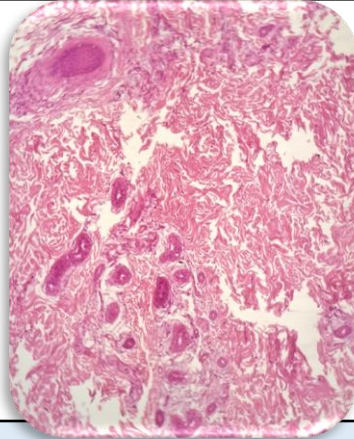

SPECIMEN

Tumor soft tissue coccygeal area

GROSSING

Received 4x3 cm greyish white tissue piece.

Microscopy

1. Section examined shows squamous lining epithelium with round oval nucleus with hyperkeratosis. Deeper tissue shows fibro collagenous tissue, blood vessels, mononuclear inflammatory cells.
2. No granuloma seen.
3. No malignant cells seen.

Note : All biopsy specimen will be stored for 15 (fifteen)days, block and slides for 5(five) years only from the date of receipt at the laboratory. No request ,for any of the above ,will be entertained after the due date.

Reference

- i) Rosai and Ackerman's Surgical Pathology.
- ii) Modern Surgical Pathology.
- iii) Shafers, 7th edition

Gulshan Yadav, MD
Consultant Pathologist