

<b>Patient Name</b>	Mrs. SARITA	<b>Client Name</b>	Vedic Hospital	<b>Specimen Received</b>	12/09/2018
<b>Age/Sex</b>	35/F	<b>Client Code</b>	MolQ1492CM	<b>Specimen Type</b>	Tissue
<b>Patient ID</b>	011809120279	<b>Ref. Doctor</b>		<b>Collection Date</b>	12/09/2018
<b>Specimen ID</b>	MOLQ/B-959/18			<b>Report Date</b>	15/09/2018

## SURGICAL PATHOLOGY REPORT

### UTERUS

#### DIAGNOSIS

#### FIBROID



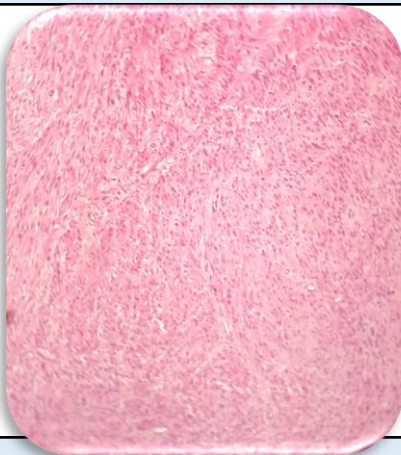

#### SPECIMEN

Uterus

#### GROSS

Received 10 x 4.8 cm uterus with cervix cut section shows 4x3 cm fibroid.

#### Microscopy

1. Section examined shows
  - Endometrium with proliferative phase
  - Myometrium with muscle bundle
  - Cervix with mononuclear inflammatory cells
  - Fibroid with interlacing muscle bundles

**Note :** All biopsy specimen will be stored for 15 (fifteen)days, block and slides for 5(five) years only from the time of receipt at the laboratory. No request ,for any of the above ,will be entertained after the due date.

#### Reference

- i) Rosai and Ackerman's Surgical Pathology.
- ii) Modern Surgical Pathology.

A handwritten signature in black ink, appearing to read 'Gulshan'.

**Gulshan Yadav, MD**  
**Consultant Pathologist**