

Patient Name	Mrs. ZAHIDA BEGUM	Client Name	A-One Collection Centre,	Specimen Received	05/09/2018
Age/Sex	37/F		Jammu & Kashmir	Specimen Type	Tissue
Patient ID	041809050004	Client Code	MolQ1767P	Collection Date	05/09/2018
Specimen ID	MOLQ/B-914-18	Ref. Doctor		Report Date	06/09/2018

SURGICAL PATHOLOGY REPORT

GALL BLADDER.

DIAGNOSIS

CHOLECYSTITIS AND CHOLELITHIASIS.

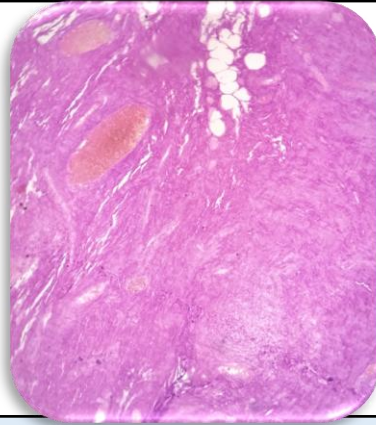

SPECIMEN

Gall Bladder.

GROSS

Received 6.2 x 3 cm greyish white tissue piece, cut section shows stones.

Microscopy

1. Section examined shows ulcerative mucosa and rokitansky aschoff sinus with fibrocollagenous tissue.

Note : All biopsy specimen will be stored for 15 (fifteen)days, block and slides for 5(five) years only from the time of receipt at the laboratory. No request ,for any of the above ,will be entertained after the due date.

Reference

- i) Rosai and Ackerman's Surgical Pathology.
- ii) Modern Surgical Pathology.

Gulshan Yadav, MD
Consultant Pathologist