

<b>Patient Name</b>	Mrs. TARA DEVI	<b>Client Name</b>	Civil Hospital-P	<b>Specimen Received</b>	05/09/2018
<b>Age/Sex</b>	52/F	<b>Client Code</b>	MolQ1681P	<b>Specimen Type</b>	Tissue
<b>Patient ID</b>	011809050190	<b>Ref. Doctor</b>		<b>Collection Date</b>	05/09/2018
<b>Specimen ID</b>	MOLQ/B-919/18			<b>Report Date</b>	08/09/2018

## SURGICAL PATHOLOGY REPORT

### UTERUS

#### DIAGNOSIS

**CHRONIC CERVICITIS**

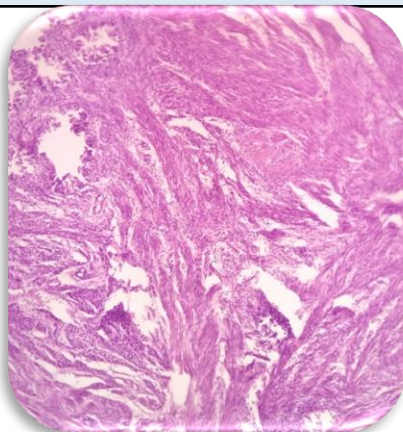

#### SPECIMEN

Uterus

#### GROSS

Received 9x3 cm uterus with cervix.

#### Microscopy

Section examined shows

Endometrium with proliferative phase

Myometrium with muscle bundle

Cervix with mononuclear inflammatory cells

**Note :** All biopsy specimen will be stored for 15 (fifteen) days, block and slides for 5 (five) years only from the time of receipt at the laboratory. No request ,for any of the above ,will be entertained after the due date.

#### Reference

- i) Rosai and Ackerman's Surgical Pathology.
- ii) Modern Surgical Pathology.

**Gulshan Yadav, MD**  
Consultant Pathologist