

Patient Name	Mr. SANJEEV	Client Name	Vedic Hospital, Gurgaon.	Specimen Received	02/09/2018
Age/Sex	38/M	Client Code	MolQ1492CM	Specimen Type	Tissue
Patient ID	011809020071	Ref. Doctor		Collection Date	02/09/2018
Specimen ID	MOLQ/B-906-18			Report Date	05/09/2018

SURGICAL PATHOLOGY REPORT
RIGHT ARTICULAR ABSCESS

DIAGNOSIS

NON-SPECIFIC INFLAMMATION

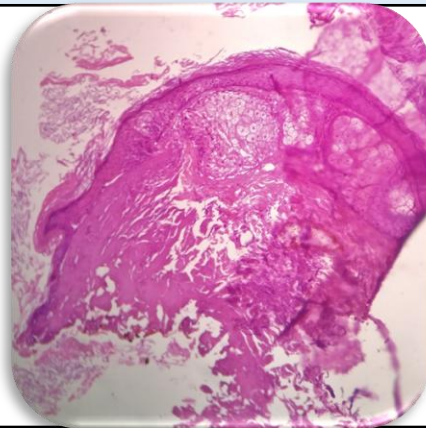

SPECIMEN

Right Articular Abscess

GROSSING

Received two tissue pieces greyish white. E/A

Microscopy

1. Section examined shows squamous lining epithelium, keratin flakes, fibro collagenous tissue piece.
2. No malignant and no granuloma seen.

Note : All biopsy specimen will be stored for 15 (fifteen) days, block and slides for 5 (five) years only from the time of receipt at the laboratory. No request ,for any of the above ,will be entertained after the due date.

Reference

- i) Rosai and Ackerman's Surgical Pathology.
- ii) Modern Surgical Pathology.

Gulshan Yadav, MD
Consultant Pathologist