

Patient Name	Mrs. SANTOSH	Client Name	Shri Balaji Multispeciality	Specimen Received	31/08/2018
Age/Sex	40/F		Hospital-Gurgaon	Specimen Type	Tissue
Patient ID	011808310238	Client Code	MolQ1269CM	Collection Date	31/08/2018
Specimen ID	MOLQ/B-900/18	Ref. Doctor		Report Date	04/09/2018

SURGICAL PATHOLOGY REPORT

UTERUS

DIAGNOSIS

LEIOMYOMA

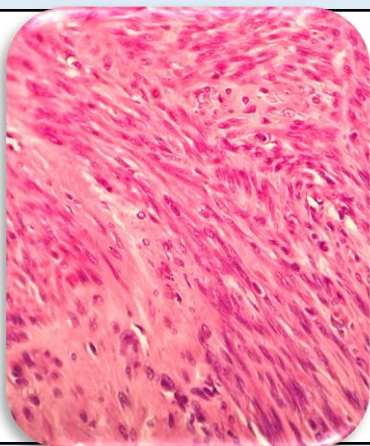

SPECIMEN

Uterus

GROSS

Received 8 x 4.2 cm uterus with cervix with bilateral tube, already cut open. 3x3 cm fibroid.

Microscopy

Section examined shows

Endometrium with proliferative phase

Myometrium with muscle bundles

Cervix with mononuclear inflammatory cells

Fibroid with interlacing muscle bundles

Bilateral tubes unremarkable.

Note : All biopsy specimen will be stored for 15 (fifteen) days, block and slides for 5 (five) years only from the time of receipt at the laboratory. No request, for any of the above, will be entertained after the due date.

Reference

- i) Rosai and Ackerman's Surgical Pathology.
- ii) Modern Surgical Pathology.

Gulshan Yadav, MD
Consultant Pathologist