

Patient Name	Mrs. SANTOSH DEVI	Client Name	Civil Hospital-P	Specimen Received	31/08/2018
Age/Sex	61/F	Client Code	M oIQ1681P	Specimen Type	Tissue
Patient ID	011808310166	Ref. Doctor	DR.MANDEEP SINGH	Collection Date	31/08/2018
Specimen ID	MOLQ/B-899-18			Report Date	03/09/2018

SURGICAL PATHOLOGY REPORT

GALL BLADDER.

DIAGNOSIS

CHOLECYSTITIS AND CHOLELITHIASIS.

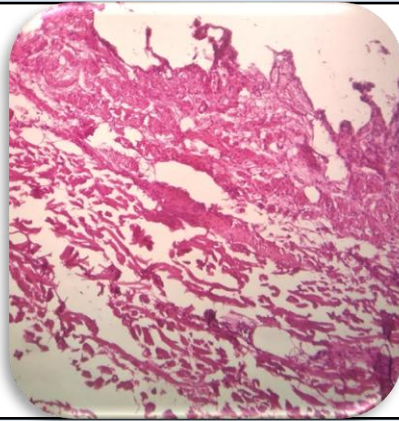

SPECIMEN

Gall Bladder.

GROSS

Received 6 x 3.2 cm autolyzed gall bladder.

Microscopy

1. Section examined shows ulcerative mucosa and Rokitansky Aschoff sinuses with fibrocollagenous tissue.

Note : All biopsy specimen will be stored for 15 (fifteen) days, block and slides for 5 (five) years only from the time of receipt at the laboratory. No request, for any of the above, will be entertained after the due date.

Reference

- i) Rosai and Ackerman's Surgical Pathology.
- ii) Modern Surgical Pathology.

**Gulshan Yadav, MD
Consultant Pathologist**