

Patient Name	Mr. ASHUTOSH	Client Name	Civil Hospital-P	Specimen Received	27/08/2018
Age/Sex	26/M	Client Code	MolQ1681P	Specimen Type	Tissue
Patient ID	011808270182	Ref. Doctor	Dr. CHITRANJAN	Collection Date	27/08/2018
Specimen ID	MOLQ/B-885/18			Report Date	28/08/2018

SURGICAL PATHOLOGY REPORT

APPENDIX.

DIAGNOSIS

ACUTE APPENDICITIS.

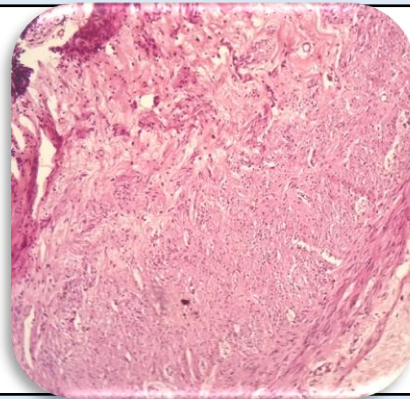

SPECIMEN

Appendix.

GROSS

Received autolyzed 5x5.5 cm tubular tissue piece.

Microscopy

1. Section examined shows autolytic changes in the tissue with lymphoid follicles with ulcerative mucosa.
2. Deeper tissue shows inflammatory cells.

Note : All biopsy specimen will be stored for 15 (fifteen) days, block and slides for 5 (five) years only from the time of receipt at the laboratory. No request, for any of the above, will be entertained after the due date.

Reference

- i) Rosai and Ackerman's Surgical Pathology.
- ii) Modern Surgical Pathology.

Gulshan Yadav, MD
Consultant Pathologist