

Patient Name	Mrs. OZRA KHAN	Client Name	Brijanand Path Lab	Specimen Received	25/08/2018
Age/Sex	67/F	Client Code	MOLQ1133CM	Specimen Type	Tissue
Patient ID	011808250096	Ref. Doctor		Collection Date	25/08/2018
Specimen ID	MOLQ/B-881/18			Report Date	28/08/2018

SURGICAL PATHOLOGY REPORT

UTERUS

DIAGNOSIS

CHRONIC CERVICITIS



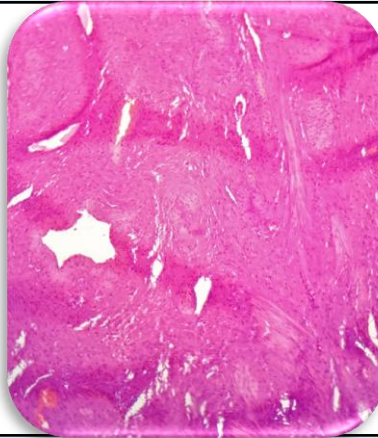

SPECIMEN

Uterus

GROSS

Received 10 x 4.8 cm uterus with cervix.

Microscopy

Section examined shows

A) Endometrium shows proliferative phase

Myometrium shows muscle bundles

Cervix shows inflammatory cells.

B) Ovary and tube unremarkable.

Note : All biopsy specimen will be stored for 15 (fifteen) days, block and slides for 5 (five) years only from the time of receipt at the laboratory. No request, for any of the above, will be entertained after the due date.

Reference

- i) Rosai and Ackerman's Surgical Pathology.
- ii) Modern Surgical Pathology.

Gulshan Yadav, MD
Consultant Pathologist