

<b>Patient Name</b>	Mrs. RAJBALA	<b>Client Name</b>	Gobind Hospital	<b>Specimen Received</b>	20/08/2018
<b>Age/Sex</b>	39/F		Gurgaon	<b>Specimen Type</b>	Tissue
<b>Patient ID</b>	011808240312	<b>Client Code</b>	MolQ1232CM	<b>Collection Date</b>	20/08/2018
<b>Specimen ID</b>	MOLQ/B-861/18	<b>Ref. Doctor</b>		<b>Report Date</b>	27/08/2018

## SURGICAL PATHOLOGY REPORT

### UTERUS WITH CERVIX WITH BILATERAL ADNEXA

#### DIAGNOSIS

#### CHRONIC CERVICITIS

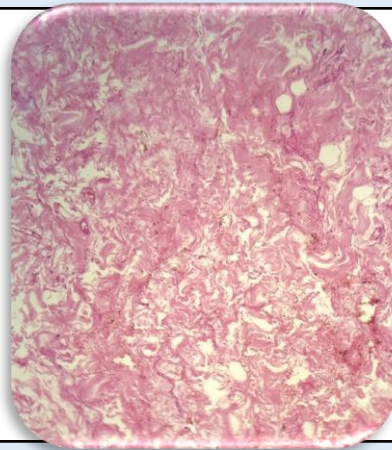

#### SPECIMEN

Uterus with Cervix with Bilateral Adnexa

#### GROSS

Received 12 x 5.7 cm uterus with cervix, ovary size 2x2, 3.2x2.4 cms, ovary shows 1x1 cm cyst.

#### Microscopy


Section examined shows

- A) Endometrium shows proliferative phase  
Myometrium shows muscle bundles  
Cervix shows mononuclear inflammatory cells.
- B) Ovary and Tube unremarkable.
- C) Other ovary shows simple cyst and tube unremarkable.

**Note :** All biopsy specimen will be stored for 15 (fifteen)days, block and slides for 5(five) years only from the time of receipt at the laboratory. No request ,for any of the above ,will be entertained after the due date.

#### Reference

- i) Rosai and Ackerman's Surgical Pathology.
- ii) Modern Surgical Pathology.

  
**Gulshan Yadav, MD**  
**Consultant Pathologist**