

<b>Patient Name</b>	Mrs. SUMAN	<b>Client Name</b>	Path Star Diagnostic	<b>Specimen Received</b>	20/08/2018
<b>Age/Sex</b>	42/F	<b>Client Code</b>	MOLQ1098CM	<b>Specimen Type</b>	Tissue
<b>Patient ID</b>	011808200238	<b>Ref. Doctor</b>		<b>Collection Date</b>	20/08/2018
<b>Specimen ID</b>	MOLQ/B-862/18			<b>Report Date</b>	23/08/2018

## SURGICAL PATHOLOGY REPORT

### UTERUS WITH CERVIX

#### DIAGNOSIS

**LEIOMYOMA**

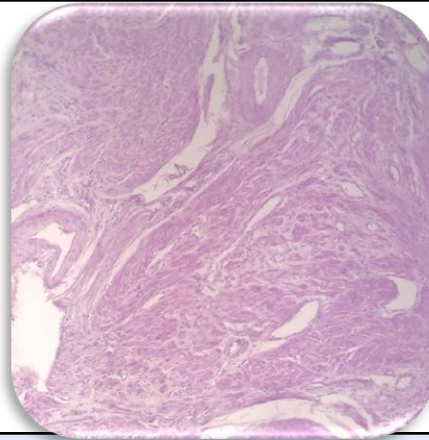

#### SPECIMEN

Uterus with Cervix

#### GROSS

Received 10 x 4 cm uterus with cervix already cut open with 2 fibroids size: 3x2, 2x2 cms.

#### Microscopy

Section examined shows

- A) Endometrium shows proliferative phase.  
Myometrium shows muscle bundles.  
Cervix shows mononuclear inflammatory cells.
- B) Fibroid show interlacing muscle bundles.

**Note :** All biopsy specimen will be stored for 15 (fifteen) days, block and slides for 5 (five) years only from the time of receipt at the laboratory. No request, for any of the above, will be entertained after the due date.

#### Reference

- i) Rosai and Ackerman's Surgical Pathology.
- ii) Modern Surgical Pathology.

**Gulshan Yadav, MD**  
Consultant Pathologist