Patient Name	Mrs. MUNESH	Client Name	R S Diagnostic	Specimen Received	18/08/2018
Age/Sex	50/F			Specimen Type	Tissue
Patient ID	011808180079	Client Code	MOLQ1062CM	Collection Date	18/08/2018
Specimen ID	MOLQ/B-857/18	Ref. Doctor		Report Date	20/08/2018

SURGICAL PATHOLOGY REPORT

UTERUS WITH CERVIX WITH BILATERAL ADNEXA

DIAGNOSIS

CHRONIC CERVICITIS

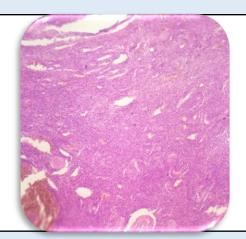

SPECIMEN

Uterus with Cervix with bilateral adnexa

GROSS

Received 10.2 x 5.6 cm uterus with cervix, ovary size: 2x3 cm, 2x2 cm.

Microscopy

Section examined shows

A) Endometrium shows proliferative phase.

Myometrium shows superficial Adenomyosis.

Cervix shows mononuclear inflammatory cells.

- B) Ovary and tube unremarkable.
- C) Other ovary and tube unremarkable.

Note: All biopsy specimen will be stored for 15 (fifteen)days, block and slides for 5(five) years only from the time of receipt at the laboratory. No request ,for any of the above ,will be entertained after the due date.

Reference

- i) Rosai and Ackerman's Surgical Pathology.
- ii) Modern Surgical Pathology.

Gulshan Yadav, MD Consultant Pathologist

Report generated at MolQ Laboratory, Gurgaon